



A Novel *Exophiala* Species Associated With Disseminated Granulomatous Inflammation in a Captive Eastern Hellbender (*Cryptobranchus alleganiensis alleganiensis*)

Cynthia Hopf^{1*}, Erin A. Graham², Connie F. C. Gibas³, Carmita Sanders³, James Mele³, Hongxin Fan², Michael M. Garner⁴, Nathan P. Wiederhold³, Robert Ossiboff^{2,5} and Noha Abou-Madi¹

OPEN ACCESS

Edited by:

Chris Walzer,
University of Veterinary Medicine
Vienna, Austria

Reviewed by:

Randy Junge,
Columbus Zoo and Aquarium,
United States
Kathryn Christine Gamble,
Lincoln Park Zoo, United States

*Correspondence:

Cynthia Hopf
crh245@cornell.edu

Specialty section:

This article was submitted to
Zoological Medicine,
a section of the journal
Frontiers in Veterinary Science

Received: 31 May 2019

Accepted: 13 January 2020

Published: 31 January 2020

Citation:

Hopf C, Graham EA, Gibas CFC, Sanders C, Mele J, Fan H, Garner MM, Wiederhold NP, Ossiboff R and Abou-Madi N (2020) A Novel *Exophiala* Species Associated With Disseminated Granulomatous Inflammation in a Captive Eastern Hellbender (*Cryptobranchus alleganiensis alleganiensis*). *Front. Vet. Sci.* 7:25. doi: 10.3389/fvets.2020.00025

¹ Department of Clinical Sciences, Cornell University College of Veterinary Medicine, Ithaca, NY, United States, ² Department of Comparative Diagnostic and Population Medicine, University of Florida College of Veterinary Medicine, Gainesville, FL, United States, ³ Fungus Testing Laboratory & Molecular Diagnostics Laboratory, Department of Pathology and Laboratory Medicine, University of Texas Health Science Center at San Antonio, San Antonio, TX, United States, ⁴ Northwest ZooPath, Monroe, WA, United States, ⁵ Department of Population Medicine and Diagnostic Sciences, Cornell University College of Veterinary Medicine, Ithaca, NY, United States

The genus *Exophiala* is composed of ubiquitous, pigmented, saprotrophic fungi and includes both terrestrial and waterborne species. Though *Exophiala* species are generally considered opportunistic pathogens, exophialosis can be an important cause of morbidity and mortality in aquatic and semi-aquatic species. Over a 6-year period, a captive 32-year-old male eastern hellbender (*Cryptobranchus alleganiensis alleganiensis*), was treated for recurring, slow growing, ventral midline cutaneous masses. Excisional biopsies were characterized histologically by granulomatous dermatitis with low numbers of intralesional, pigmented fungal conidia and hyphae. Bacterial and fungal cultures of the masses and skin were negative on two separate submissions. Polymerase chain reaction amplification of a short fragment of the fungal 28S large subunit (LSU) ribosomal RNA was positive with 100% nucleotide sequence identity to several species of *Exophiala*. Following recurrence after successive rounds of antifungal therapy, euthanasia was elected. At necropsy, similar dermal granulomatous inflammation and intralesional pigmented fungal elements as observed in excisional biopsies formed a thick band in the dermis and extended through the coelomic body wall. Visceral dissemination was noted in the lung and kidney. Postmortem DNA sequence analysis of a large portion of the fungal LSU as well as the internal transcribed spacer (ITS) from a portion of frozen affected dermis identified the fungus as a novel species, *Exophiala* sp. 1 (UTHSCSA R-5437).

Keywords: amphibian, chromoblastomycosis, chromomycosis, cryptobranchid, exophialosis, fungus, phaeohyphomycosis, salamander

INTRODUCTION

Native to the United States, hellbenders (*Cryptobranchus alleganiensis*) are large aquatic salamanders represented by two subspecies: the eastern hellbender (*C. a. alleganiensis*) and the Ozark hellbender (*C. a. bishopi*). *Cryptobranchus a. alleganiensis* ranges from New York to Georgia, through Tennessee and the Ohio River Valley to the Ozarks and inhabit clear, swift-flowing streams with rocky bottoms (1). Wild populations have been declining due to historical overharvesting for the pet trade, and are now threatened by habitat deterioration and infectious disease outbreaks (*Batrachochytrium dendrobatidis* [Bd]) (1–4). The eastern hellbender was designated as a species of special concern in New York State in 1983 and is listed as near-threatened by the IUCN Red List. Conservation efforts have focused on head-start and reintroduction programs, habitat restoration, and disease surveillance (1, 5). Some reported health problems in the eastern hellbender include traumatic injuries, neoplasia (epidermal papilloma, squamous cell carcinoma, Sertoli cell tumor, and poorly differentiated sarcoma), and infections with *Saprolegnia* or *Bd* (1).

Phaeohyphomycosis is a disease caused by a heterogeneous group of septate dark-walled phaeoid fungi that can cause both subcutaneous and systemic infections. Over 100 species of melanized fungi are in this category, including *Exophiala* and *Cladophialophora*, that both belong to the order *Chaetothyriales* (6). *Exophiala* species can be opportunists or pathogens of immunocompetent humans and have also caused disease in fish, amphibians, and invertebrates (7). Study of the taxonomy and clinical disease characteristics of *Exophiala* species is ongoing with updates in their classification. This report characterizes a unique morphologic presentation of fatal phaeohyphomycosis in an eastern hellbender associated with an undescribed species of *Exophiala*.

CASE PRESENTATION

A 32-year-old male eastern hellbender (*C. a. alleganiensis*), wild caught as a juvenile, was examined following the discovery of a chain of small, nodular masses noted along the ventral midline. The masses were slow-growing and initially involved only the skin. Two excisional surgeries were performed 31 months apart due to the recurrence of the condition.

For surgical procedures the hellbender was anesthetized in a bath solution of 0.1% MS222 (Ethyl 3-aminobenzoate methanesulfonate, Millipore Sigma, Darmstadt, Germany) buffered with sodium bicarbonate. Induction was achieved after 15 min and anesthesia was maintained by covering the body of the hellbender with gauzes soaked with a buffered 0.05% solution of MS222. Heart rate was monitored using a Doppler ultrasonic flow detector and depth of anesthesia was gauged by the lack of righting reflex and response to surgical stimulation. No increase in the concentration of MS222 was required throughout the procedure. For both anesthetic procedures, the hellbender recovered completely after 2 fresh water bath changes and 20 min after the anesthesia was discontinued.

During the first surgery, the ventral midline masses involved only the skin. The larger masses were excised for diagnostic purposes. Post-operative treatment included enrofloxacin (Baytril 22.7 mg/ml, Bayer, Shawnee Mission, Kansas 66201 USA) 5 mg/kg given intra-coelomically. Butorphanol (0.5 mg/L) bath solution (Dolorex 10 mg/ml, Merck, Madison, New Jersey, 07940 USA) was used for analgesia for the first 24 h. Eleven days post-operatively, the skin wound dehiscence over 2–3 mm but the coelomic wall closure remained intact and the skin healed by second intention without further complication. Microscopically the lesions consisted of dermal granulomatous inflammation. A Fite's acid fast stain revealed no acid fast positive bacteria within the lesions. A Gomori methenamine silver (GMS) stain identified scattered and infrequent spherical yeast-like structures that were difficult to find in foci of inflammation. Culture and PCR were not attempted at this time and treatment was declined as euthanasia was considered. The hellbender healed and no recrudescence of the masses was noted for several years.

Three and a half years after the initial surgery, new masses were discovered, and a second surgery was performed. The masses had invaded into the coelomic wall. They were excised using radiosurgery and blunt dissection in the anesthetized animal. The chain of masses removed measured 9 × 4.5 × 2 cm. Sections of the mass were submitted for aerobic bacterial culture, fungal culture, and histologic analysis.

Cultures for bacteria and fungi were negative. Histologic findings were similar to the previous biopsy and were characterized by granulomatous dermatitis with epidermal ulceration, edema, and hyperplasia (Figures 1A,B). Low numbers of pigmented, round to oval-shaped conidia (6.5 to 8.5 μm diameter) were present in small clusters within granulomatous foci (Figure 1B). Rare non-branching hyphae with thin, non-parallel, pigmented walls ranging from 5 to 10 μm in diameter and sporadic septation were also noted. A GMS stain revealed that the conidia and hyphae were intensely argyrophilic (Figure 1C) and demonstrated positive cytochemical reactivity with a Fontana-Masson stain for melanin, consistent with a pigmented fungus (phaeohyphomycosis) (Figure 1D). No acid-fast bacteria were highlighted with Ziehl-Neelsen or Fite-Faraco staining.

Nucleic acids were extracted from scrolls of paraffin-embedded skin using a commercially available kit (DNeasy Blood and Tissue Kit, QIAGEN, Germantown, Maryland, USA), and fungal DNA was amplified by polymerase chain reaction (PCR) using universal primers that target a variable region within the large 28S subunit (8). An amplicon of approximately 260 bp was sequenced bidirectionally (Genomics Facility, Biotechnology Resource Center, Cornell University), assembled and edited of primer sequence (Geneious R10; Auckland, New Zealand) for a final product size of 224 bp, and compared for homology with sequences in GenBank (<https://www.ncbi.nlm.nih.gov/genbank/>). The resultant product exhibited 100% nucleotide identity to a number of *Exophiala* species, including *Exophiala opportunistica* (KP347962.1), *E. bonariae* (KR781083.1), and *E. cancerae* (KF928502.1).

Post-operative treatment consisted of 5 mg/kg of enrofloxacin injected subcutaneously (SC) in a pocket of electrolyte solution

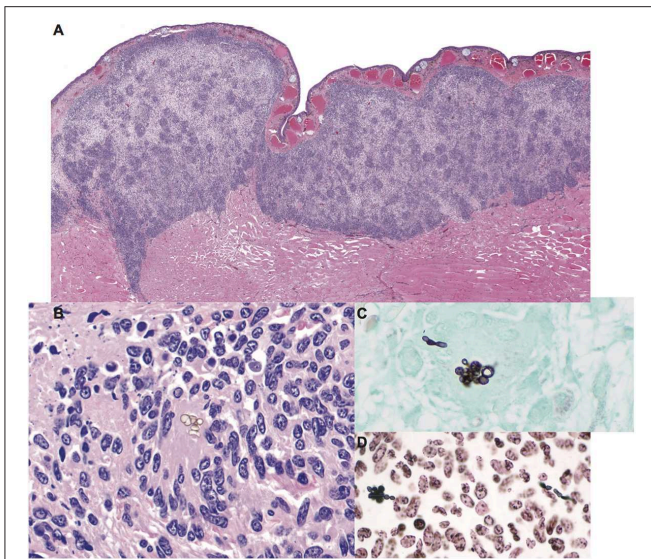

FIGURE 1 | Granulomatous mycotic dermatitis in an eastern hellbender (*Cryptobranchus alleganiensis alleganiensis*). **(A)** The dermis is expanded by a band of nodular to diffuse granulomatous inflammation with focal epidermal attenuation and extension through underlying striated muscle fibers. Hematoxylin and eosin (HE). **(B)** Small, sporadic, clusters of extracellular pigmented conidia are surrounded by numerous epithelioid macrophages and multinucleated giant cells amid scattered pyknotic and karyorrhectic cellular debris (HE). **(C)** Fungal elements are argyrophilic; conidia are accompanied by rare hyphae with thin, non-parallel walls and sporadic septation. Gomori methenamine silver (GMS). **(D)** Conidia and hyphae exhibit positive cytochemical reactivity within the fungal wall, consistent with a pigmented (melanin) fungus. Fontana-Masson.



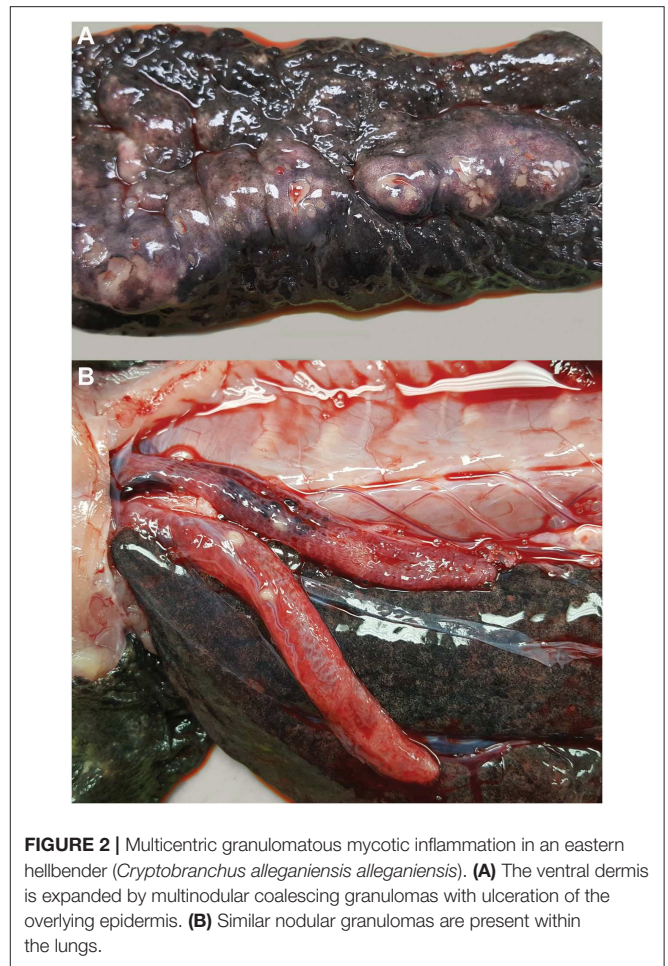

FIGURE 2 | Multicentric granulomatous mycotic inflammation in an eastern hellbender (*Cryptobranchus alleganiensis alleganiensis*). **(A)** The ventral dermis is expanded by multinodular coalescing granulomas with ulceration of the underlying epidermis. **(B)** Similar nodular granulomas are present within the lungs.

(Normosol-R, Hospira Inc, Lake Forest, IL 60045 USA), and meloxicam (Metacam 5 mg/ml, Boehringer Ingelheim, St. Joseph, MO 64506 USA) 0.2 mg/kg also given SC every other day for 8 and 6 days respectively. In light of the histology and PCR results, itraconazole (Sporanox, 10 mg/ml, Janssen Pharmaceutica N.V. Beerse, Belgium) was added at a dose of 5 mg/kg once daily hidden in the prey food item. A total of only 18 treatments of itraconazole over the course of 30 days were successfully administered due to hypophagia and poor compliance. Itraconazole was discontinued after the 18th successful administration. The surgical wound healed without complication. The hellbender's appetite improved. Two years after the second surgery, the masses recurred at the same location with ulceration of the skin. Due to the recurrence of the lesions and the extent of the masses, euthanasia was elected.

POST-MORTEM DIAGNOSTICS

Gross necropsy revealed a chain of multinodular, coalescing, and ulcerated dermal masses of the ventral coelomic body wall (**Figure 2A**). The masses had a gross appearance similar to those of previous surgical excisions, and were concentrated in the region of the two previous surgical incisions. The masses extended through the body wall and were multifocally visible through the coelomic mesothelium. Multiple, white-tan

nodular masses were also present in the lungs (**Figure 2B**) and the kidneys. No gross abnormalities were noted in other visceral organs. Several tissues were sampled and fixed in 10% neutral buffered formalin for microscopic examination and frozen for further testing, including the body wall sections of granulomatous lesion, sections of skin and mass, left distal thoracic limb, eye, brain, heart, urinary bladder, lungs, liver, spleen, kidneys, pancreas, intestines, segments of small and large intestine, and testicular tissue.

Histologic examination confirmed the presence of generalized granulomatous dermatitis associated with pigmented fungal elements as noted in historical excisional biopsies (**Figures 1A–D**). Granulomatous inflammation extended into the muscle of the coelomic body wall, but did not penetrate into the coelomic cavity. Evidence of visceral mycotic dissemination was noted in the lung and kidney and was characterized by moderate to severe granulomatous pneumonia and nephritis with low numbers of intralesional pigmented fungi as described in the skin lesions.

A 1 cm³ sample of frozen, affected dermis collected at the time of necropsy was lysed in a Precellys[®] Evolution tissue homogenizer (Bertin Technologies, Montigny-le-Brettonneux FRANCE) and genomic DNA was extracted using EZ1 DNA

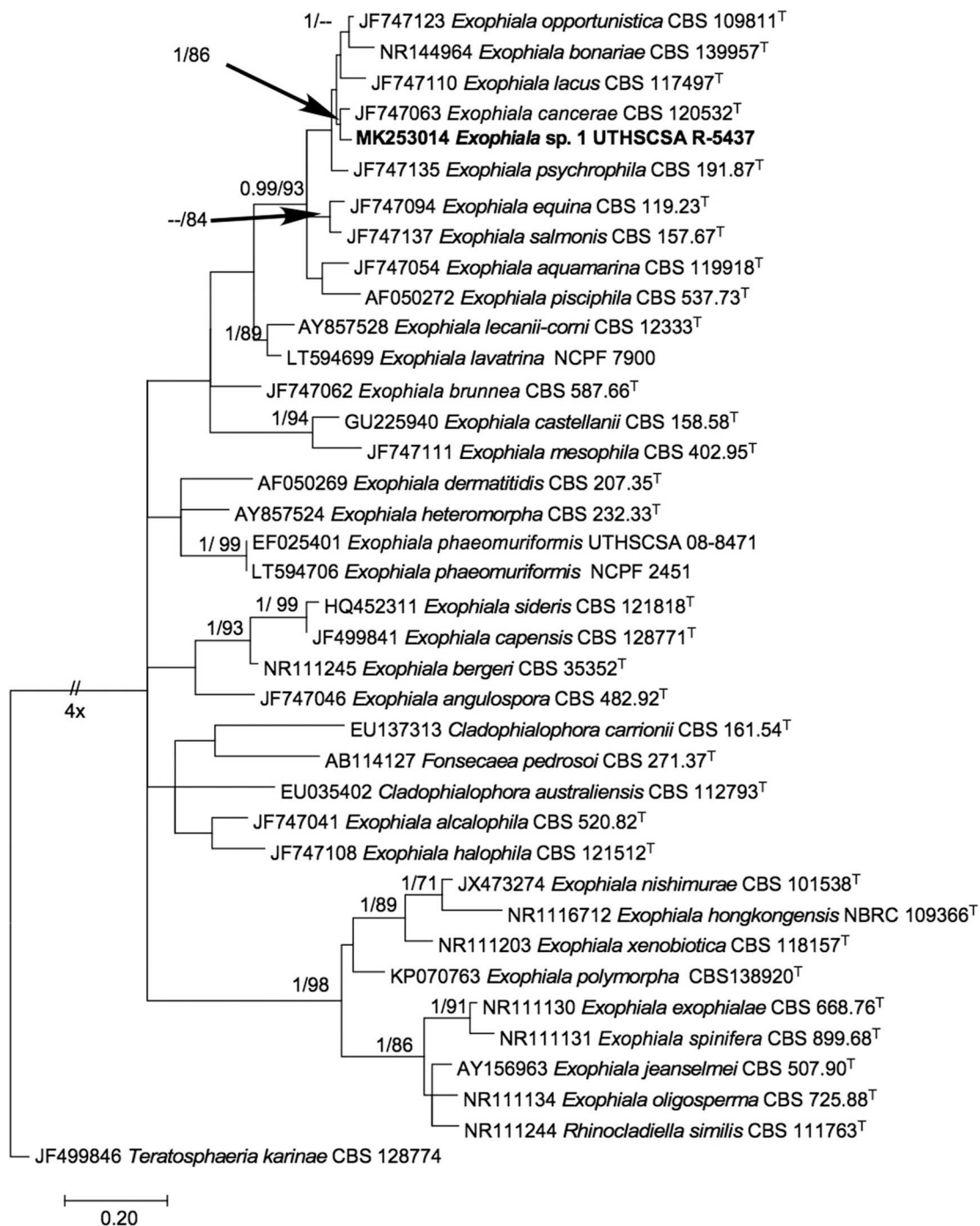

FIGURE 3 | Phylogenetic tree inferred from ITS sequences showing the relationship of *Exophiala* sp. UTHSCSA R-5437 to known *Exophiala* species. Branch lengths are proportional to phylogenetic distance. ML bootstrap support values (1000 resampling, Right) >70% and posterior probability values from Bayesian inference (Left) > 0.90 are shown above the branches. *Teratosphaeria karinae* CBS 128774^T was designated as outgroup. ^T, type strain; CBS, CBS-KNAW Fungal Biodiversity Center culture collection, The Netherlands; NBRC, National Biological Resource Center, Japan; NCPF, UK National Collection of Pathogenic Fungi, PHE UK National Mycology Reference Laboratory and School of Biological Sciences, University of Bristol, Bristol, United Kingdom; UTHSCSA, Fungus Testing Lab, University of Texas Health Science Center at San Antonio, Texas USA. Sequence accession numbers are indicated in front of species names.

(28, 29); however, *Exophiala* species infections are commonly encountered in fish and amphibians during routine diagnostic investigations of captive collections (personal observations, MG).

Diagnostic techniques used in cases of phaeohiphomycoses include impression smear cytologic exam, histologic exam, culture, molecular identification, and phylogenetic analysis

(23, 28, 29). In the present case, the fungus was identified histologically followed by molecular screening. Initial antemortem PCR results on a short segment of the 28S ribosomal large subunit identified the species as an *Exophiala*. Differentiation from other closely related species was not possible based on the short size and conserved nature of the targeted region. Attempts to culture the organism were unsuccessful. Different *Exophiala* species have similar morphologic and physiologic characteristics and can be difficult to differentiate based on clinical signs, gross necropsy, and histologic examination. The organism of this report had unique features in histologic section that differed considerably from the more commonly observed infections. In hematoxylin and eosin stained sections of infected tissue, *Exophiala* typically forms long, streaming, yellow, slender hyphae and occasional branching elements with parallel cell walls. In this salamander, the lesions were chronic, with minimal necrosis, and the fungal agent was present in low numbers primarily as small yeast-like or septate conidial forms, with only rare hyphae observed. In this regard, infection with this organism in hellbenders or other species could possibly be misconstrued as a different fungus, or be overlooked due to the low density of organism in tissue sections.

Identification of *Exophiala* species is challenging because they are highly pleomorphic and produce synanamorphs in their life cycles (10, 30, 31). Although these species are generally recognizable as *Exophiala*, identification is difficult using morphological and other phenotypic criteria because almost identical structures are observed even with phylogenetically distantly related species (10). DNA sequencing and the increasing availability of sequences in public databases (e.g., GenBank) improved fungal identification and led to the discovery of novel species as well as reclassification of species in their natural groupings. ITS sequences in *Exophiala* and related species have been found to have variabilities caused by stutter formation in PCR products making this target unreliable for identification (10). However, short fragments in the ITS2 region have differences in nucleotide composition that are stable allowing them to be used as barcodes by clinical diagnostic laboratories for the identification of medically important black yeasts and relatives (10). In this case, the barcode did not give a species identity because the *Exophiala* strain in this study did not match with any of the species in the database and could represent a new species. ITS phylogenetic analysis showed that this sequence is closely related with *E. cancerae* (BPP1.00/ BT 86%); however pairwise ITS sequence comparison with that of *E. cancerae* showed 15 base pair differences. Based on the in-house Bioedit barcode identifier sequence BLASTn result, BLASTn results in GenBank and phylogenetic

analysis, this organism is as a putatively novel *Exophiala* species closely related to *E. cancerae*. Confirmation and description of this organism as a new species is not possible at this time because of the lack of viable culture of the organism and failure to sequence other gene loci for a multi-gene phylogenetic analysis.

Treatment options for *Exophiala* species are limited. In humans, this includes radiation therapy, amputation, resection followed by skin grafts, and systemic administration of amphotericin B and 5-fluorocytosine (32). Ketoconazole and acridine dyes combined with excisional surgery were unsuccessful in a marine toad (*Bufo marinus*) (33). Treatment was successful in an Aldabra tortoise (*Geochelone gigantea*) infected with *Exophiala oligosperma* (27). In the present case, two surgeries with aggressive debridement of the masses, followed by oral itraconazole failed to resolve the infection. Without a culture, the appropriateness of itraconazole therapy could not be confirmed. Poor compliance may have been caused by post-operative stress, the increased feeding frequency to match the treatment schedule, or a side effect of the drug. Decreased frequency of the treatment was attempted, but the hellbender remained hypophagic and the treatment was ultimately discontinued. Treatment in bath water might have been successful and was considered but declined due to husbandry considerations.

DATA AVAILABILITY STATEMENT

The datasets generated for this study can be found in the GenBank, <https://www.ncbi.nlm.nih.gov/>.

ETHICS STATEMENT

The care and treatment of this animal, as well as the testing performed post-mortem were approved by the Rosamond Gifford Zoo (Syracuse, NY, USA) Animal Care Committee and the Rosamond Gifford Zoo (Syracuse, NY, USA) IACUC committee.

AUTHOR CONTRIBUTIONS

CH, and NA-M performed the medical and surgical management of this case, the submission of the samples to necropsy, writing of the manuscript. CG, CS, JM, HF, and NW performed the molecular and genetic analysis on the samples provided. MG, RO, and EG processed the tissues for histopathologic examination, and performed the analysis of the results. All authors discussed the results and commented on the manuscript.

REFERENCES

1. Junge RE. Hellbender medicine. In: Miller RE, Fowler M, editor. *Fowler's Zoo and Wild Animal Medicine Current Therapy*. (2012). p. 260–4.
2. Souza MJ, Gray MJ, Colclough P, Miller DL. Prevalence of infection by *Batrachochytrium dendrobatidis* and ranavirus in Eastern hellbenders (*Cryptobranchus alleganiensis alleganiensis*) in eastern Tennessee. *J Wildl Dis*. (2012) 48:560–6. doi: 10.7589/0090-3558-48.3.560
3. Bales EK, Hyman OJ, Loudon AH, Harris RN, Lipps G, Chapman E, et al. Pathogenic chytrid fungus *Batrachochytrium dendrobatidis*, but not, *B. salamandrivorans*, detected on Eastern Hellbenders. *PLoS ONE*. (2015) 10:e0116405. doi: 10.1371/journal.pone.0116405

4. Wheeler BA, Prosen E, Mathis A, Wilkinson RF. Population declines of a long-lived salamander: a 20+-year study of hellbenders, *Cryptobranchus alleganiensis*. *Biol Conserv.* (2003) 109:151–6. doi: 10.1016/S0006-3207(02)00136-2
 5. New York State Department of Conservation. *Eastern Hellbender Fact Sheet*. Available online at: <https://www.dec.ny.gov/animals/7160.html> (accessed January 29, 2019).
 6. Nyaoke A, Weber ES, Innis C, Stremme D, Dowd C, Hinckley L. Disseminated phaeohyphomycosis in weedy, *Phyllopteryx taeniolatus*, and leafy, *Phycodurus eques*, seadragons caused by species of *Exophiala*, including a novel species. *J Vet Diagn Invest.* (2009) 21:69–79. doi: 10.1177/104063870902100111
 7. de Hoog GS, Vicente VA, Najafzadeh MJ, Harrak MJ, Badali H, Seyedmousavi S. Waterborne *Exophiala* species causing disease in cold-blooded animals. *Persoonia.* (2011) 27:46–72. doi: 10.3767/003158511X614258
 8. Sandhu GS, Kline BC, Stockman L, Roberts GD. Molecular probes for diagnosis of fungal infections. *J Clin Microbiol.* (1995) 33:2913–9. doi: 10.1128/JCM.33.11.2913-2919.1995
 9. Porteous NB, Grooters AM, Redding SW, Thompson EH, Rinaldi MG, De Hoog GS, et al. Identification of *Exophiala mesophila* isolated from treated dental unit waterlines. *J Clin Microbiol.* (2003) 41:3885–89. doi: 10.1128/JCM.41.8.3885-3889.2003
 10. Heinrichs G, de Hoog GS, Haase G. Barcode identifiers as a practical tool for reliable species assignment of medically important black yeast species. *J Clin Microbiol.* (2012) 50:3023–30. doi: 10.1128/JCM.00574-12
 11. Hall TA. BioEdit: a user-friendly biological sequence alignment editor and analysis program for windows 95/98/NT. *Nucleic Acids Symp Series.* (1999) 41:95–8.
 12. Yong LK, Wiederhold NP, Sutton DA, Sandoval-Denis M, Lindner JR, Fan H, et al. Morphological and molecular characterization of *Exophiala polymorpha* sp. nov. isolated from *Sporotrichoid lymphocutaneous* lesions in a patient with *Myasthenia gravis*. *J Clin Microbiol.* (2015) 53:2816–22. doi: 10.1128/JCM.00622-15
 13. Borman AM, Fraser M, Szekely A, Larcombe DE, Johnson EM. Rapid identification of clinically relevant members of the genus *exophiala* by matrix-assisted laser desorption ionization–time of flight mass spectrometry and description of two novel species, *Exophiala campbellii* and *Exophiala lavatrina*. *J Clin Microbiol.* (2017) 55:1162–76. doi: 10.1128/JCM.02459-16
 14. Edgar RC. Muscle: a multiple sequence alignment method with reduced time and space complexity. *BMC Bioinformatics.* (2004) 5:113. doi: 10.1186/1471-2105-5-113
 15. Rambaut A. *Se-Al: Sequence Alignment Editor, version 2.0 alpha 11 Carbon [Computer program]*. Oxford University (2002). Available online at: <http://tree.bio.ed.ac.uk/software/seal/> (accessed May 21, 2019).
 16. Kumar S, Stecher G, Tamura K. MEGA7: molecular evolutionary genetics analysis version 7.0 for bigger datasets. *Mol Biol Evol.* (2016) 33:1870–74. doi: 10.1093/molbev/msw054
 17. Nei M, Kumar S. *Molecular Evolution and Phylogenetics*. New York, NY: Oxford University Press (2000).
 18. Posada D, Crandall KA. Selecting the best-fit model of nucleotide substitution. *Syst Biol.* (2001) 50:580–601. doi: 10.1080/10635150118469
 19. Felsenstein J. Confidence limits on phylogenies: an approach using the bootstrap. *Evolution.* (1985) 39:783–91. doi: 10.1111/j.1558-5646.1985.tb00420.x
 20. Ronquist F, Huelsenbeck JP. MRBAYES 3: Bayesian phylogenetic inference under mixed models. *Bioinformatics.* (2003) 19:1572–4. doi: 10.1093/bioinformatics/btg180
 21. Metropolis NA, Rosenbluth W, Rosenbluth MN, Teller AH, Teller E. Equations of state calculations by fast computing machines. *J Chem Phys.* (1953) 21:1087–91. doi: 10.1063/1.1699114
 22. Crous PW, Schumacher RK, Akulov A, Thangavel R, Hernández-Restrepo M, Carnegie AJ. New and interesting fungi. 2. *Fungal Syst Evol.* (2019) 3:57–34. doi: 10.3114/fuse.2019.03.06
 23. Pare JA. Fungal diseases of amphibians: an overview. *Vet Clin Exot Anim.* (2003) 6:315–26. doi: 10.1016/S1094-9194(03)00006-9
 24. Bizjak-Mali L, Zalar P, Turk M, Babič MN, Kostanjšek R, Gunde-Cimerman N. Opportunistic fungal pathogens isolated from a captive individual of the European blind cave salamander *Proteus anguinus*. *Dis Aquat Organ.* (2018) 129:15–30. doi: 10.3354/dao03229
 25. Manharth A, Lemberger K, Mylniczenko N, Pinkerton M, Pessier AP, Kammeier P, et al. Disseminated phaeohyphomycosis due to *Exophiala* species in a *Galapagos tortoise*, *Geochelone nigra*. *J Herp Med Surg.* (2005) 15:20–6. doi: 10.5818/1529-9651.15.2.20
 26. Joyner PH, Shreve AA, Spahr J, Fountain AL, Sleeman JM. Phaeohyphomycosis in a free-living eastern box turtle (Terrapene Carolina Carolina). *J Wildl Dis.* (2006) 42:883–8. doi: 10.7589/0090-3558-42.4.883
 27. Stringer EM, Garner MM, Proudfoot JS, Ramer JC, Bowman MR, Heng HG, et al. Phaeohyphomycosis of the Carapace in an Aldabra Tortoise (*Geochelone gigantea*). *J Zoo Wildl Med.* (2009) 40:160–7. doi: 10.1638/2008-0035.1
 28. Miller EA, Montali RJ, Ramsay EC, Rideout RA. Disseminated chromoblastomycosis in a colony of ornate-horned frogs (*Ceratophrys ornata*). *J Zoo Wildl Med.* (1992) 23:433–8.
 29. Overy DP, Groman D, Giles J, Duffy S, Rommens M, Johnson G. *Exophiala angulospora* causes systemic mycosis in atlantic halibut: a case report. *J Aquat Anim Health.* (2015) 27:12–9. doi: 10.1080/08997659.2014.953266
 30. Cañete-Gibas CF, Wiederhold NP. The black yeasts: an update on species identification and diagnosis. *Curr Fungal Infect Rep.* (2018) 12:59–65. doi: 10.1007/s12281-018-0314-0
 31. de Hoog GS, Takeo K, Yoshida S, Gottlich E, Nishimura K, Miyaji M. Pleoanamorphic life cycle of *Exophiala* (*Wangiella*) dermatitidis. *Antonie Van Leeuwenhoek.* (1994) 65:143–53. doi: 10.1007/BF00871755
 32. Sudduth EJ, Crumbley AJ. Phaeohyphomycosis due to *exophiala* species: clinical spectrum of disease in humans. *Clin Infect Dis.* (1992) 15:639–44. doi: 10.1093/clind/15.4.639
 33. Bube A, Burkhardt E, Weiss R. Spontaneous chromomycosis in the marine toad (*Bufo marinus*). *J Comp Pathol.* (1992) 106:73–7. doi: 10.1016/0021-9975(92)90069-7
- Conflict of Interest:** The authors declare that the research was conducted in the absence of any commercial or financial relationships that could be construed as a potential conflict of interest.
- The handling Editor declared a past co-authorship with one of the authors RO.
- Copyright © 2020 Hopf, Graham, Gibas, Sanders, Mele, Fan, Garner, Wiederhold, Ossiboff and Abou-Madi. This is an open-access article distributed under the terms of the Creative Commons Attribution License (CC BY). The use, distribution or reproduction in other forums is permitted, provided the original author(s) and the copyright owner(s) are credited and that the original publication in this journal is cited, in accordance with accepted academic practice. No use, distribution or reproduction is permitted which does not comply with these terms.